

Current Issues in Pharmacy and Medical Sciences

Formerly ANNALES UNIVERSITATIS MARIAE CURIE-SKLODOWSKA, SECTIO DDD, PHARMACIA

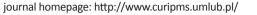



Increasing efficacy of treatment in patients with steatohepatitis and concomitant chronic colitis

Elina G. Manzhalii^{1*®}, Valentyna O. Moyseyenko^{1®}, Tetyana M. Falalyeyeva^{2®}, Olena I. Tsyryuk^{2®}, Vitaliy E. Kondratiuk^{1®}, Taras D. Nykula^{1®}

¹ Department of Internal Medicine propedeutics No. 2, Bogomolets National Medical University, T. Shevchenko 13, 01601, Kyiv, Ukraine
 ² Educational and Scientific Centre «Institute of Biology and Medicine», Taras Shevchenko National University of Kyiv, Vladimirskaya 64, 01601, Kyiv, Ukraine

ARTICLE INFO ABSTRACT Received 20 December 2017 This paper presents the results of a study of patients with nonalcoholic steatohepatitis, Accepted 26 April 2018 alcoholic steatohepatitis, and drug-induced liver injury with concomitant colitis and the development of biliary insufficiency that manifests as a significant decrease in the volume Keywords: phosphatidylcholine, of bile acids and bile. In patients with liver injury and concomitant colitis, changes in glycyrrhizic acid, intestinal microflora were marked. After a combination therapy of this pathology with steatohepatitis, phosphatidylcholine and glycyrrhizic acid, an improvement of biochemical, clinical drug-induced liver injuries, indicators was observed, as well as a decrease in fatty degeneration and reduction of biliary insufficiency, elastographic indicators of liver fibrosis. The introduction of the drug formulations chronic colitis. phosphatidylcholine and glycyrrhizic acid in the complex of conservative treatment of liver injury with concomitant colitis helps to prevent hepatic and intestinal complications and to increase the treatment efficacy of these diseases.

INTRODUCTION

The continuous and recurrent course of hepatic and intestinal diseases is accompanied by a progressive structural and functional damage of these organs and is accompanied by a significant decrease in quality of life. This allows considering these diseases in terms of being both important medical and social problems and envisages the search for new directions of improving treatment and prevention of this pathology [1-5].

According to the literature, 37% of all patients with chronic colitis (CC) are diagnosed with fatty infiltration of the liver [6,7]. The course of hepatic and intestinal diseases is often accompanied by the damage to the intestinal microflora that contributes to the development of metabolic disorders and chronic intoxication [3]. Excessive accumulation of free radicals and lipid peroxidation products is one of the leading pathogenetic mechanisms of hepatocellular lesions due to the damage to the lipid layer of cell membranes and to metabolic disorders in the liver with the subsequent development of biliary insufficiency (BI) [8,9]. Bacterial overgrowth syndrome plays an important role in the development of hepatic steatosis [10-12]. In addition,

* Corresponding author	
e-mail: elinam@ukr.net	

damage to the liver and the intestine can result from the side effects of drugs such as: nonsteroidal anti-inflammatory glucocorticoids, salazopyrazins, statins, antihypertensives, proton pump inhibitors etc. [13-17].

The practical importance of this paper consists in clarifying the mechanisms of progression of steatohepatitis and chronic colitis, improving the efficacy of this pathology treatment with the use of a modern nano-hepatoprotector. While there are data on treatment of hepatic and/or intestinal diseases [6], this paper emphasizes treatment of patients with steatohepatitis and concomitant chronic colitis.

The study objective is evaluation of the treatment efficacy of steatohepatitis with concomitant chronic colitis using phosphatidylcholine and glycyrrhizic acid.

MATERIALS AND METHODS

Eighty-seven patients with steatohepatitis in combination with chronic colitis were examined in the gastroenterology day hospital of the advisory diagnostic center in Podolsk district of the city of Kiev, including those with non-alcoholic steatohepatitis (NASH) – 38 (44%), alcoholic steatohepatitis (ASH) – 28 (32%), drug-induced liver injury (DILI) – 21 (24%). For establishing the accurate diagnosis of liver injury, standard diagnostic criteria were used for NASH [6,10], ASH [18] and DILI [9]. Seventy-nine percent of the patients were obese, 39% had type 2 diabetes. The body mass index varied from 16.8 to 32.5 kg/m². Among the examined patients, there were 54 (62%) women and 33 (38%) men aged 28 to 68 (mean age $- 44.9 \pm 9.4$ years).

All patients, depending on the treatment, were assigned into 2 groups: in the experimental group, in addition to the basic therapy, phosphatidylcholine and glycyrrhizic acid was administered (Ph&GA treatment) (the Anatomical Therapeutic Chemical Classification code A05BA); the patients in the control group remained on basic treatment without phosphatidylcholine and glycyrrhizic acid.

Each group was subdivided into three subgroups depending on the first-listed diagnosis (NASH, ASH, DILI). All analyzed subgroups were equivalent by diagnosis, age and sex. Basic therapy included a low animal fat diet (30-90 g/day), with restriction of particularly rapidly digestible fats (150 mg/day). As a part of basic treatment, the patients received detoxication therapy (Rheosorbilact). Treatment of ASH included alcohol abstinence, increase in proteins in the diet (up to 1.0-1.5 g/kg), increase in unsaturated fatty acids, and administration of ursodeoxycholic acid drugs. In CC, the patients were administered derivatives of mesalazine, budenoside (depending on the type of colitis), preparations with antibacterial action (not absorbed) and probiotics, which contained in their composition 2 billion microorganisms, 95% of which were Lactobacillus rhamnosus R0011, 5% - Lactobacillus acidophilius R0052.

According to the the Ph&GA treatment, the nano-hepatoprotector combining essential phospholipids (65 mg) of plant origin (phosphatidylcholine) and sodium salt of glycyrrhizic acid (35 mg) from the licorice root were administered in intravenous bolus in the form of 2.5 g of dry lyophilized powder diluted in 10 ml of water for injection, once daily for 10 days, then 2 capsules 3 times daily for subsequent 3 months.

The diagnosis was verified on the basis of a complex of clinical laboratory studies (general clinical tests, intestinal endoscopy, coprogram and stool culture, fractional

multi-moment duodenal intubation). To study the functional state of the liver, alanine-aminotransferase (ALT), aspartate aminotransferase (AST), γ -glutamyl transpeptidase (GGTP) activity, the levels of cholesterol, triglycerides, high-, low and very low density lipoproteins, total and direct bilirubin, blood total proteins, fasting glycaemia and glycemia 2 hours after glucose challenge, blood pressure were studied; insulin resistance index was calculated.

All patients underwent ultrasound investigation (apparatus: Aixplorer®, Supersonic Imagine, France) with shear wave elastography, which allows gaining objective information about the stiffness and elastic properties of the liver tissue during routine real-time ultrasonic scanning. The presence of hepatic fibrosis was determined by the propagation of elastic waves of 20-30 ultrasonic pulses, followed by calculating the average values of the deformation pressure (in kPa) [19]. Patients with viral hepatic lesions (hepatitis B, C viral markers, Epstein-Bar virus, and cytomegalovirus), autoimmune hepatitides were not enrolled in the study. To exclude helminthic invasion, chlamydiosis and toxoplasmosis, enzyme immunoassay was used.

According to the principles of the Helsinki Declaration, all the patients were fully apprised of the subject matter of treatment and the drug properties. The Statistical processing was performed by means of the SPSS 13 system.

RESULTS AND THEIR DISCUSSION

Our findings indicate that after treatment of liver injury and concomitant CC in two experimental groups (standard treatment and with addition of phosphatidylcholine and glycyrrhizic acid), patients were diagnosed with significantly decreased manifestation of the syndromes that are presented in Table 1. Under the Ph&GA treatment the percentage of patients with diagnosed symptoms was extremely less (Table 1).

During the study of coprograms, in the Ph&GA treatment group, there were only % (p<0.05) patients with fatty stools (grey or light colour) compared to % in the standard treated group and 87% at baseline. On endoscopic investigation, significant decrease of occurrence of hyperaemia, the presence of granulation tissue, edema and bleeding were determined after treatment with equal effectiveness in both treated groups. In the Ph&GA treated group there were more pronounced improvement of main histological features. Thickening of subepithelial collagen table of more than 10 μ m, as well as inflammatory cellular infiltration with the presence of plasmocytes in the infiltrate and the presence of areas of cellular neutrophilic infiltrations around the capillaries were not diagnosed after the Ph&GA treatment.

By way of fractional multi-moment duodenal intubation, we saw a significant increase in the density of gallbladder bile, a decrease in pH of portions of gallbladder and liver bile in the conditions of liver diseases with concomitant CC. The Ph&GA treatment was more effective for improvement

	Type of liver injury with concomitant CC										
	NAS	iH, CC (n=	=38)	ASI	H, CC (n=	28)	DILI, CC (n=21)				
Symptoms	Before treatment% After standart treatment % Ph&GA treatment%		Before treatment %	After standart treatment %	Ph&GA treatment%	Before treatment %	After standart treatment %	Ph&GA treatment%			
dyspeptic	91*	72*#	9 ^{#&}	97*	78*#	15#&	88*	68*#	17*#&		
astheno- vegetative	82*	43*#	15*#&	94*	70*#	56*#&	54*	45*#	37*#&		
cholestatic	37*	11#	9#	92*	37*#	39*#	87*	45*#	41*#		
pain	31*	10*#	2#&	16*	12*	4#&	29*	25*	14*#&		
cutaneous	13*	11*	7#&	16*	10#	8#	21*	17*	15*#		
lipidosis	89*	65*#	5#&	85*	82*	61*#	32*	27*#	3#&		
carbohydrate metabolism disorder	56*	44*#	26*#&	46*	42*	17*#&	35*	21*#	9**		
fatty stools	83*	71*#	47 ^{*#&}	87*	76*#	54*#&	62*	51*#	34*#&		

 Table 1. The percentage of patients with disease symptoms after the Ph&GA treatment of liver diseases with concomitant CC

- differences are significant as compared to indicators in healthy people (p<0.001)
 # - differences are significant as compared to indicators in patients before treatment

(p<0.05)

 $\ddot{\&}$ - differences are significant as compared to patients standard treated (p<0.05)

of these parameters than standard treatment. As Table 2 shows, in the liver bile (portion C), in patients with liver injury and concomitant CC, a significant decrease in the level of bile acids is noted, as well as a significant decrease in secreted bile volume, as compared to the groups without CC. Under the Ph&GA treatment, we observed a significant increase in choleresis and the flow rate of bile acids (Table 2). On comparison of the two schemes of treatment, the more pronounced influence of phosphatidylcholine and glycyrrhizic acid on biliary secretion was observed.

What is more, under the influence of the treatment (Table 3), an amelioration of biochemical indicators, which characterise the condition of the liver in chronic colitides, was displayed. The frequency of significant changes was higher in the groups receiving phosphatidylcholine and glycyrrhizic acid as compared to those without them.

During the study of hepatic parenchymal elasticity in patients receiving phosphatidylcholine and glycyrrhizic acid, positive dynamics were noted. In patients with NASH and CC after treatment, the indicators were 5.9±0.7 kPa, which corresponds to the F0-F1 stage of hepatic fibrosis, according to the Metavir scale, and is significantly lower than the indicators in the patients before treatment (6.7±1.3 kPa, F1 according to the Metavir scale) at p<0.001. In patients with ASH and CC, the indicators after treatment were 6.1 ± 0.8 kPa, which corresponds to the F0-F1 stage of hepatic fibrosis, according to Metavir scale, and is significantly lower than the indicators in the patients before treatment (7.8±1.1 kPa F1, according to Metavir scale) at p<0.001 and 5.7±1.1 kPa in patients with DILI and CC after treatment, which also corresponds to the F0-F1 stage of hepatic fibrosis according to the

Table 2. Indicators of biliary secretion after the Ph&GA treatment of liver diseases with concomitant CC

Indicators of bile portions		Type of liver injury with concomitant CC									
		NASH, CC (n=38)			ASI	H, CC (n=	28)	NASH, CC (n=21)			
		Before treatment	After standart treatment	Ph&GA treatment	Before treatment	After standart treatment	Ph&GA treatment	Before treatment	After standart treatment	Ph&GA treatment	
Portion B	Bile acids, mmol/h	17.3± 0.85	18,15± 0,98	21.4± 0.75 ^{#&}	15.4± 1.04	17,12± 0,78	25.5± 0.09 ^{#&}	21.5± 0.13	21,87± 0,94	23.48± 0.13	
Portion C	Bile acids, mmol/h	2.48± 0.17*	3,01± 0,11*	5.45± 0.17*#&	2.37± 0.11*	3,08± 0,4*	4.17± 0.19*#&	3,76± 0.33*	3,9± 0,31*	5.26± 0.32 ^{#&}	
	Bile volume per hour	74±3*	89±6*	114±5*#&	77±5*	90±6*	125±4*#&	84±7*	96±5*	117±6*#&	

* - differences are significant as compared to indicators in healthy people (p<0.001);

- differences are significant as compared to indicators in patients before treatment (p<0.05); & - differences are significant as compared to patients standard treated (p<0.05).</p>

Table 3. Dynamics of biochemical indicators after the Ph&GA treatment of liver diseases with concomitant CC

	Type of liver injury with concomitant CC									
	NAS	H, CC (n=	=38)	ASI	H, CC (n=	28)	DILI, CC (n=21)			
Indicators	Before treatment	After standart treatment	Ph&GA treatment	Before treatment	After standart treatment	Ph&GA treatment	Before treatment	After standart treatment	Ph&GA treatment	
Total bilirubin, µmol/l	19.7±	17±	15±	24±	22±	16±	27.7±	23,8±	19±	
	2.3*	2,1*	2.58*#	2.8*	2.7*	2.4*#&	2.5*	2.3*	2.4*#&	
Direct bilirubin, µmol/l	7.0±	5,9±	3.5±	6.7±	6,1±	3.8±	7.0±	6,5±	3.4±	
	0.4*	0,7*	0.6*#&	0.3*	0,4*#	0.5*#&	0.3*	0,4*	0.6*#&	
ALT, IU/I	49±	39±	21±	64±	47±	22±	84±	56±	32±	
	1.7*	2,5*#	2.4* ^{#&}	2.3*	2.9*#	2.7* ^{#&}	2.7*	2,8*#	2.4*#&	
AST, IU/I	44±	35±	22±	72±	54±	28±	57±	37±	19±	
	2.1*	2,8*#	2.3*#&	1.4*	2,2*#	2.9*#&	3.1*	3,4*#	2.3*#&	
GGTP, IU/I	37.8±	29±	19.1±	69.1±	49±	27.6±	53.8±	30,1±	19.1±	
	2.1*	1,9*#	2.4*#&	2.7*	2.6*#	2.9*#&	2.1*	2,6*#	2.4* ^{#&}	
Cholesterol, µmol/l	7.1±	6,7±	5.4±	6.4±	5,9±	4.5±	6.1±	5,5±	5.8±	
	0.4*	0,8*	0.7* ^{#&}	0.6*	0,8*	0.3*#&	0.4*	0,5*	0.7*	
Total proteins, g/l	55±3*	56±5*	60±3*	59±7*	60±5*	62±4	55±3*	58±4*	60±3*	
Albumins, %	37±	42±	45±	33±	39±	40±	35±	40±	44.0±	
	2.9*	2,5*	2.4*#	2.7*	2,9*#	2.5*#	2.7*	2,1*	2.8* ^{#&}	

* - differences are significant as compared to indicators in healthy people (p<0.001);
 # - differences are significant as compared to indicators in patients before treatment (p<0.05);

& - differences are significant as compared to patients standard treated (p<0.05).

Table 4. The percentage of patients with altered intestinal microflora composition after the Ph&GA treatment of liver diseases with concomitant CC

Microflora indicators		Type of liver injury with concomitant CC									
			NASH, CC (n=38)			ASH, CC (n=28)		DILI, CC (n=21)			
		Before treatment%	After standart treatment %	Ph&GA treatment%	Before treatment %	After standart treatment %	Ph&GA treatment%	Before treatment %	After standart treatment %	Ph&GA treatment%	
	>107 CFU/g (norm)	18*	37*#	74#&	11*	12*	18*#&	19*	35*#	52*#&	
Bifido- bacteria	<107 CFU/g (below normal)	66*	33*#	24#&	61*	68*	79*#&	57*	52*	38*#&	
	Absent	16*	30*#	2&	28*	20*#	3#&	24*	13*#	10*#	
	>107 CFU/g (norm)	6*	41*#	64 ^{&}	18*	24*	68#&	14	47*#	76#&	
Lacto- bacteria	<107 CFU/g (below normal)	52*	32*#	23 ^{&}	71*	59*#	21#&	72*	39*#	24#&	
	Absent	42*	27*#	13*&	11^{*}	17*#	11*&	14*	14*	0#&	
Pathogenic or opportunistic pathogenic microflora		71*	36*#	13ª	63*	40*#	25*#&	71*	62*	14#&	

differences are significant as compared to indicators in healthy people (p<0.001);

- differences are significant as compared to indicators in patients before treatment (p<0.05);

& - differences are significant as compared to patients standard treated (p < 0.05).

Metavir scale and is significantly lower than the indicators in the patients before treatment (6.5 ± 1.1 kPa F1, according to the Metavir scale) at p<0.001.

After combination therapy with the use of phosphatidylcholine and glycyrrhizic acid, We noted in the stool culture of 51% of patients, the growth of bifidobacteria, as well as the growth of lactobacteria in 68% of all patients; also a significant decrease in the number of Staphylococci, yeasts, Bacteroides, Protei, Cytobacter, Klebsiellae in 36% of all patients (Table 4). These results indicated greater potency of the Ph&GA treatment for restoration of microflora in patients, compared to standard scheme.

In different liver dysfunctions, phosphatidylcholine and glycyrrhizic acid phospholipids embed into cellular membranes, and contribute to the stabilisation of cellular membranes, and thus, demonstrate hepatoprotective effects. As our data show, hepatoprotectors, particularly, phosphatidylcholine and glycyrrhizic acid should be included into the treatment complexes in patients with steatohepatitides of different aetiology and concomitant chronic colitis

Glycyrrhizic acid has an anti-inflammatory action in the liver and in other organs, since it stimulates the immune system. Glycyrrhizin is included into the APASL (the Asian Pacific Association for the Study of the Liver) guidelines for treatment of chronic hepatitis C [2]. Both phosphatidylcholine and glycyrrhizic acid exert a pronounced antiinflammatory and anti-oxidative effect, so they are beneficial for treatment of intestinal diseases [14,15]. The drug prevents further spread of pathologic microflora and accelerates recovery.

CONCLUSIONS

- Under the influence of the drug formulation phosphatidylcholine and glycyrrhizic acid, a normalisation of the properties of bile and its secretion is observed. This has a positive effect on the functioning of the liver and the intestines. In addition, an improvement of biochemical indicators is seen, which is evidence of the activation of membrane enzymes necessary for normalisation of carbohydrate, fat and protein metabolism, reduction of manifestations of fatty degeneration. Furthermore, a decrease in the number of elastographic indicators of liver fibrosis is noted.
- 2. The use of phosphatidylcholine and glycyrrhizic acid in combination therapy in patients with NASH, ASH, DILI and concomitant CC contributes to enhancement of the anti-inflammatory, hepatoprotective effect and the normalisation of the intestinal microflora.

ORCID iDs

Elina Manzhalii Dhttps://orcid.org/0000-0003-0920-4627 Valentyna Moyseyeko Dhttps://orcid.org/0000-0003-1402-6028 Tetyana Falalyeyeva Dhttps://orcid.org/0000-0002-3139-6453 Olena I. Tsyryuk Dhttps://orcid.org/0000-0003-4863-286X Vitaliy E. Kondratiuk Dhttps://orcid.org/0000-0002-4891-2338 Taras Nykula Dhttps://orcid.org/0000-0001-5919-694X

REFERENCES

- Abenavoli L, Falalyeyeva T, Boccuto L, Tsyryuk O, Kobyliak N. Obeticholic Acid: A New Era in the Treatment of Nonalcoholic Fatty Liver Disease. *Pharmaceuticals*. 2018;11(104):10.
- Machado MV, Cortez-Pinto H. Non-alcoholic fatty liver disease: what the clinician needs to know. *World J Gastroenterol*. 2014; 20:12956-80.

- Manzhalii E, Virchenko O, Falalyeyeva T, Beregova T, Stremmel W. Treatment efficacy of a probiotic preparation for non-alcoholic steatohepatitis: A pilot trial. J Dig Dis. 2017;18(12):698-703.
- Neuman MG, French SW, French BA, Seitz HK, Cohen LB, Mueller S, et al. Alcoholic and non-alcoholic steatohepatitis. *Exp Mol Pathol.* 2014;97(3):492-510.
- Kondro M, Mykhalchyshyn G, Bodnar P, Kobyliak N, Falalyeyeva T. Metabolic profile and morpho-functional state of the liver in rats with glutamate-induced obesity. *Curr Issues Pharm. Med. Sci.* 2013;2(4):379-81.
- Drapkina OM, Korneeva OH, Ivashkin VT. [Treatment of nonalcoholic steatohepatitis in metabolic syndrome: focus on the essential phospholipids]. *Lechaschiy Vrach*. 2010;2:43-5.
- Gerok V, Blum KhE. [Liver and biliary system]. M.: MEDpressinform; 2009:199.
- 8. Bataller R, Gao B. Liver fibrosis in alcoholic liver disease. *Semin Liver Dis.* 2015;35:146-56.
- 9. Weiler S, Merz M, Kullak-Ublick GA. Drug-induced liver injury: the dawn of biomarkers? *F1000 Prime Rep.* 2015;7:34.
- Polunina TE, Maev IV. [Nonalcoholic fatty liver disease: epidemiology, pathogenesis, diagnosis, treatment]. *Gastroenterologiya*. 2012;1. Article in Russian
- Voieikova DO, Kondro MM, Falaleyeva TM, Ostapchenko LI. Activity of enzymes of mitochondrial electron transport chain of rat hepatocytes under different steatosis. *Research Journal of Pharmaceutical, Biological and Chemical Sciences.* 2016;7(4):752-5.
- Kondro M., Kobyliak N, Virchenko O, Falalyeyeva T, Beregova T, Bodnar P. Multiprobiotic therapy from childhood prevents the development of nonalcoholic fatty liver disease in adult monosodium glutamate-induced obese rats. *Curr Issues Pharm. Med. Sci.* 2014;2(4):243-5.
- 13. Baykova IE, Nikitin IG. [Drug liver]. Ross. Med. Zhurn. 2009;1. Article in Russian
- Buyeverov AO, Yeshanu VS, Mayevskaya MV, Ivashkin VT. [Application of essential phospholipids in complex therapy of steatohepatitis of the mixed origin]. *Klin. Persp. Gastroenterol. Hepatol.* 2008;1:17-22. Article in Russian
- 15. Weismuller TJ, Lankisch TO. [Biliary diseases new insights and developments]. *Dtsch. Med. Wochenschr.* 2011;136:713.
- 16. Kompanets I, Korotkiy A, Karpovets T, Ostapchenko L, Pilipenko S, Yankovskiy D. The interferon production and 2',5'-oligoadenylatesynthetase activity in rat spleen lymphocytes at hypoacidity evoked by omeprazole injection and at administration of multiprobiotic «SYMBITER*». *Curr Issues Pharm. Med. Sci.* 2013;2(4):398-400.
- Korotkyi O, Vovk A, Blokhina O, Dvorshchenko K, Falalyeyeva T, Abenavoli L et al. Effect of Chondroitin Sulfate on blood serum cytokine profile during Carrageenan-induced edema and Monoiodoacetate-induced osteoarthritis in rats. *Rev Recent Clin Trials*. 2018;2.
- Khomeriki SG, Khomeriki NM. [Alcoholic liver disease: pathogenesis, morphological manifestations, differential diagnosis and pathogenetic approaches to therapy]. *Gastroenterologiya*. 2012;1. Article in Russian
- Velkov VV. [Non-invasive biomarkers of fibrosis. Good-bye, biopsy?] Kliniko-laboratornyy consilium. 2009:30.